

Variations in measured ER, PR, and HER2 status in synchronous and asynchronous paired breast cancer (BC) tumors

<u>Clayton Yates¹</u>, Sherri Z. Millis², William L. Gluck³, Zoran Gatalica², Sandeep Reddy², Joyce O'Shaughnessy⁴, Windy M. Dean-Colomb⁵ ¹Tuskegee University, AL; ²Caris Life Sciences, Phoenix, AZ; ³Greenville Health System Cancer Institute; ⁴Baylor Sammons Cancer Center, Texas Oncology, TX ; ⁵Lafayette General Health, Louisiana State University School of Medicine, LA,

Abstract

Background: That tumor heterogeneity exists and evolves over time is well appreciated but how often to biopsy patients' metastatic BC is not well established.

Methods: Immunohistochemical (IHC) and *in situ* hybridization (ISH) analysis of estrogen receptor (ER), progesterone receptor (PR), androgen receptor (AR), and HER2 in 337 cases with >1 asynchronous primary/metastatic BC molecular profiles and in 40 cases with >1 synchronous molecular profiles was performed at a single institution. We evaluated differences in ER, PR and HER2 status in same or contralateral breast, and in primary vs. locally recurrent or metastatic BC's.

Results: We identified a change in ER or HER2 status in 8 (31%) synchronous BCs and in 55 (16%) primary/recurrent BCs, including in biopsies of distinct tumor foci within the same breast or metastatic organ site.

Of the 8 synchronous bilateral primary BC's, 4 (50%) had discordant ER results (ER, PR, and HER2 negative [TN] vs. ER+); 5 of 18 (28%) with two or more metastatic foci tested within the same organ had discordant ER results; 23% of BCs with biopsies of different organ sites had discordant ER results.

Of the 55 paired primary/metastatic BCs, 15% of the discordant findings were in cases with biopsies from two different metastatic sites, 19% were in cases with one metastatic and one primary or local recurrent biopsy, and 23% were from 2 primary biopsies or from primary and locally recurrent disease. Discordance was bidirectional from either TN to ER+ or ER+ to TN, and independent of discordance in HER2.

Conclusions: Standard systemic treatment of BC relies on reliable assessment by IHC analysis of ER, PR, and HER2. Within a patient, ER and HER2 status are not always concordant between lesions within the same breast, between bilateral BCs, and between distinct foci in a metastatic organ site. Patients are at risk of not being treated for the most clinically important foci of BC if the biopsy(s) obtained are not representative of the more aggressive areas of disease. Profiling should be performed on multiple BC samples both at diagnosis and at each time of recurrence/progression in the cancer continuum, to more accurately reflect the tumor profile at the time of treatment.

Patient ER, PR, HER2 Status

Table 1A. 337 patients with >1 asynchronous molecular profile (tissue from primary or metastatic).

ER, PR, H Status

TN

HR+/HER2 HR+/HER2 HR-/HER2+ Not availab HR?/HER2 HR?/HER2

Figure 1. Comparison of ER, PR, HER2 concordance between case samples profiled synchronously or asynchronously A. Asynchronous **B.** Synchronous

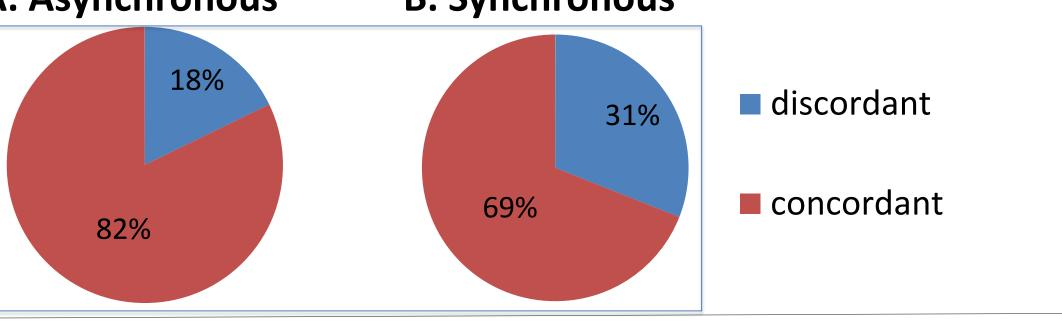

Figure 2. Comparison frequency and type of change in status between profiles. Status at first profile **A-D** vs. status at 2nd profile (designated by color as shown to right).

Table 1B. 40 patients with >1 synchronous molecular profile (tissue from primary or metastatic).

Status at First Profile	Status at Last Profile
132	136
148	143
24	14
23	25
8	15
2	3
0	1
	First Profile 132 148 24 23 8 2 2

ER, PR, HER2 Status Tissue B	#
TN	11
HR+/HER2-	23
HR-/HER2+	1
HR-/HER2+	1
TN	4
	Tissue B TN HR+/HER2- HR-/HER2+ HR-/HER2+

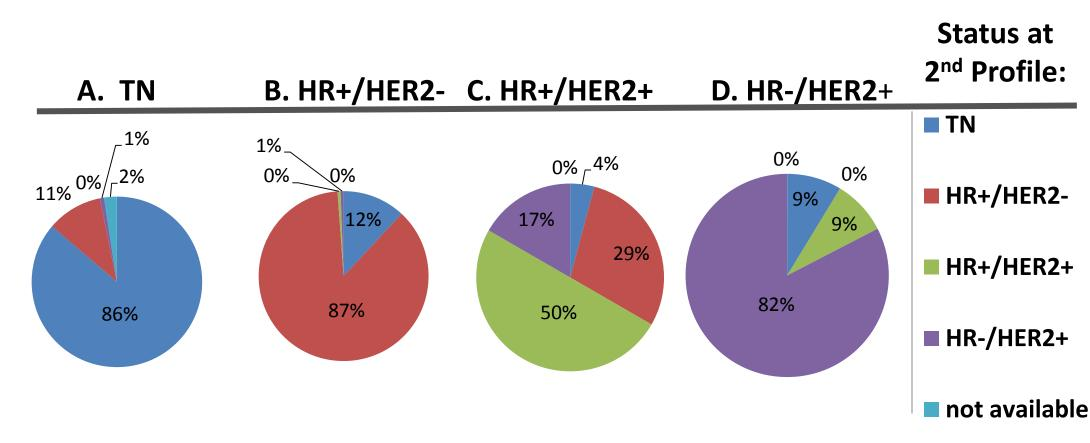

same organ or same breast. Seven cases had a difference in HR status in the two tissues tested and represented here. Of the 6 cases with no change between tissues, 4 were HR+/HER2- (3 were also AR+) and 2 were TN (one each AR+ or AR-). nd = not documented: nt = not tested

					,.	nd = not documented; nt = not tested	
	Patient	Age	Subtype; AR status	Synchronous: Same breast or same met site	Primary or Met	Available Clinical Details	
	1	56	56	HR+/HER2-; AR+	Breast, right	Μ	Tissue tested is from diagnosis; has since
	1 56			HR+/HER2-; AR-	Breast, right same block	Μ	metastasized.
	6	61	HR+/HER2-; nt	Breast, right	Μ	6 cm high-grade infiltrating ductal carcinoma is present associated with	
			TN; AR+	Breast, right	Μ	ulceration of the skin	
	7 55	55	TN; AR-	Breast, left	Μ	Infiltrating mammary carcinoma with	
			HR+/HER2-; AR+	Breast, left	Μ	neuroendocrine features	
	-	53	HR+/HER2-; AR+	Breast, right	nd	Two separate (10:00 and 6:00) foci of moderately differentiated invasive ductal	
	8		53 TN; AR+	Breast, right	nd	carcinoma, 1.4 cm and 1.0 cm. in greate dimension	
	9	38	HR+/HER2-; AR+	Breast, right	Μ	Infiltrating carcinoma with mixed ductal	
			TN; AR-	Breast, right	Μ	and lobular features, high grade (grade 3)	
	10	57	0 57	HR+/HER2-; AR+	Upper-outer quadrant, right breast	nd	Lower outer and additional lower outer, biopsy: Poorly differentiated invasive
				10 21	TN; AR+	Lower-outer quadrant, right breast	nd
	13	51	HR+/HER2+; AR+	CNS	Μ	Left frontal (ER-) and left parietal (ER+)	
	10	JT	HR-/HER2+; AR+	CNS	Μ	tumors excised	
	HR and HER2 expression was determined by IHC, data not shown						

NC = no changepositive negative





Table 2. Analysis of 13 synchronous profiles obtained from

Table 3. Association of ER/PR changes with AR change.

295 cases with results for ER, PR, and AR were evaluated.

- \uparrow =HR goes from negative to
- \downarrow = HR goes from positive to

ER/PR	AR	# of cases
\uparrow	\uparrow	4
\uparrow	NC	7
\uparrow	\downarrow	4
NC	\uparrow	24
NC	NC	205
NC	\checkmark	24
\checkmark	\uparrow	3
\downarrow	NC	18
\checkmark	\downarrow	6

Case Report

44 year-old patient initially diagnosed with well to moderately differentiated adenocarcinoma of breast; ER+, PR+ and received treatments. 4 years later HER2 was tested and was negative. 11 years after initial diagnosis patient presented with a cough. Evaluation revealed multiple bilateral pulmonary nodules, liver metastases, and bone metastases. LDH was normal and CA 15-3 was substantially elevated at 1004.9. Biopsy of the right middle lobe and pleura revealed grade 2 adenocarcinoma compatible with her known infiltrating ductal carcinoma, but now ER+, PR-, HER2+ (FISH-). By yr. 13, the patient was found to have grade 3, poorly differentiated metastatic adenocarcinoma of the breast with florid overexpression of HER2. Patient was given Herceptin, with a fairly prolonged period of disease control, now at 21 years post diagnosis.

Conclusions

- the time of treatment.
- or progesterone changes.

References

- 797-802.
- (2011) 422-430.
- *Cancer* (2015) in press.





• Within a patient, ER and HER2 status are not always concordant between lesions within the same breast, between bilateral BCs, and between distinct foci in a metastatic organ site. • Patients are at risk of not being treated for the most clinically important foci of BC if the biopsy(s) obtained are not representative of the more aggressive areas of disease. • Profiling should be performed on multiple BC samples both at diagnosis and at each time of recurrence/progression in the cancer continuum, to more accurately reflect the tumor profile at

Changes in androgen receptor are not dependent upon estrogen

1. Yang, Y, et al. Changes in ER, PR and HER2 receptors status after neoadjuvant chemotherapy in breast cancer. *Pathology Research and Practice* 209 (2013)

2. Van de Ven, S. et al. Discordances in ER, PR and HER2 receptors after neoadjuvant chemotherapy in breast cancer. Cancer Treatment Reviews 37

Millis et al. Predictive biomarker profiling of >6,000 breast cancer patients shows heterogeneity in TNBC, with treatment implications *Clinical Breast*